

Patient Name	Mrs. ARATI MOHANTY	Client Name	Polaris Hospital	Specimen Received	21/12/2018
Age/Sex	63/F		Gurgaon	Specimen Type	Tissue
Patient ID	011812210230	Client Code		Collection Date	21/12/2018
Specimen ID	MOLQ/B-1453/18	Ref. Doctor		Report Date	25/12/2018

SURGICAL PATHOLOGY REPORT

Sebaceous cyst

DIAGNOSIS

Infected Keratogenous Cyst

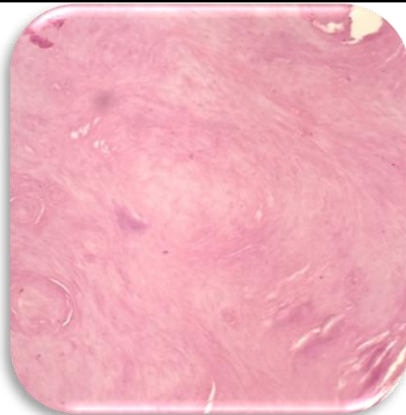

SPECIMEN

Sebaceous cyst

GROSS

Received 1x1cm greyish white tissue piece.

Microscopy

1. Section examined shows keratin flakes with inflammatory cells.
2. No malignant and no granuloma seen.

Note : All biopsy specimen will be stored for 15 (fifteen)days, block and slides for 5(five) years only from the time of receipt at the laboratory. No request ,for any of the above ,will be entertained after the due date.

Reference

- i) Rosai and Ackerman's Surgical Pathology.
- ii) Modern Surgical Pathology.

**Gulshan Yadav, MD
Consultant Pathologist**