

Patient Name	Miss. KIRITI	Client Name	Brijanand Path Lab	Specimen Received	22/12/2018
Age/Sex	18/F	Client Code	MOLQ1133CM	Specimen Type	Tissue
Patient ID	011812220011	Ref. Doctor		Collection Date	22/12/2018
Specimen ID	MOLQ/B-1457/18			Report Date	25/12/2018

SURGICAL PATHOLOGY REPORT

Fibroadenoma (Breast)

DIAGNOSIS

FIBROADENOMA

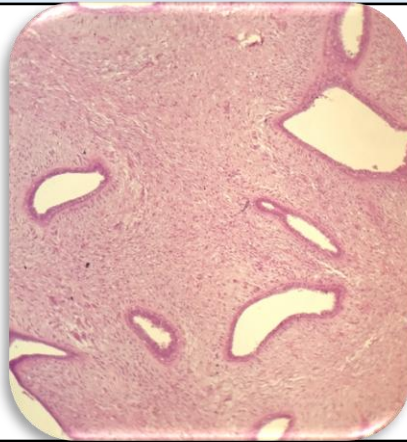

SPECIMEN

Fibroadenoma (Breast)

GROSS

Received 4x3 cm greyish white tissue piece.

Microscopy

1. Section examined shows cystically dilated ducts with cuboidal epithelium with small round nucleus surrounded by fibro collagenous tissue.
2. No granuloma seen. No malignant cells seen.

Note : All biopsy specimen will be stored for 15 (fifteen)days, block and slides for 5(five) years only from the time of receipt at the laboratory. No request ,for any of the above ,will be entertained after the due date.

Reference

- i) Rosai and Ackerman's Surgical Pathology.
- ii) Modern Surgical Pathology.

Gulshan Yadav, MD
Consultant Pathologist