

<b>Patient Name</b>	<b>Mrs. SATYWATI DEVI- 21863</b>	<b>Client Name</b>	Pushpanjali Hospital (Rewari)	<b>Specimen Received</b>	21/12/2018
<b>Age/Sex</b>	44/F	<b>Client Code</b>	MolQ1789CM	<b>Specimen Type</b>	Tissue
<b>Patient ID</b>	011812210242	<b>Ref. Doctor</b>		<b>Collection Date</b>	21/12/2018
<b>Specimen ID</b>	MOLQ/B-1455/18			<b>Report Date</b>	25/12/2018

## SURGICAL PATHOLOGY REPORT

### Right Ankle Swelling (Lateral Aspect)

#### DIAGNOSIS

**GANGLION CYST**

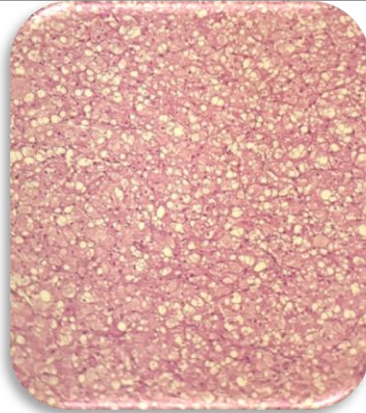

#### SPECIMEN

Right Ankle Swelling (Lateral Aspect)

#### GROSS

Received 4.2 x 3.9 cm cystic greyish white tissue piece.

#### Microscopy

- Section examined shows fibrocollagenous tissue, mature adipose cells, blood vessels and nerve bundles

**Note :** All biopsy specimen will be stored for 15 (fifteen)days, block and slides for 5(five) years only from the time of receipt at the laboratory. No request ,for any of the above ,will be entertained after the due date.

#### Reference

- Rosai and Ackerman's Surgical Pathology.
- Modern Surgical Pathology.

**Gulshan Yadav, MD**  
Consultant Pathologist