

<b>Patient Name</b>	Mrs. ARATI MOHANTY	<b>Client Name</b>	Polaris Hospital	<b>Specimen Received</b>	21/12/2018
<b>Age/Sex</b>	63/F		Gurgaon	<b>Specimen Type</b>	Tissue
<b>Patient ID</b>	011812210230	<b>Client Code</b>		<b>Collection Date</b>	21/12/2018
<b>Specimen ID</b>	MOLQ/B-1453/18	<b>Ref. Doctor</b>		<b>Report Date</b>	25/12/2018

## SURGICAL PATHOLOGY REPORT

### Sebaceous cyst

#### DIAGNOSIS

**Infected keratinous cyst**

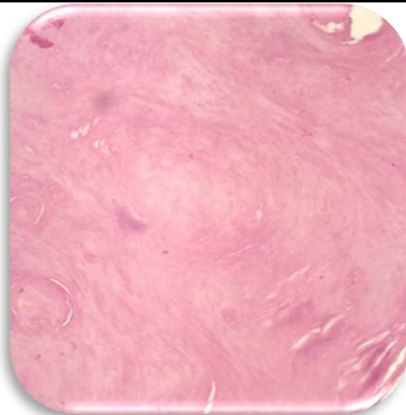

#### SPECIMEN

Sebaceous cyst

#### GROSS

Received 1x1cm greyish white tissue piece.

#### Microscopy

1. Section examined shows keratin floccules with inflammatory cells.
2. No malignant and no granuloma seen.

**Note :** All biopsy specimen will be stored for 15 (fifteen)days, block and slides for 5(five) years only from the time of receipt at the laboratory. No request ,for any of the above ,will be entertained after the due date.

#### Reference

- i) Rosai and Ackerman's Surgical Pathology.
- ii) Modern Surgical Pathology.

**Gulshan Yadav, MD**  
Consultant Pathologist