

Patient Name	Mr. MOHD AZADAR	Client Name	Polaris Hospital	Specimen Received	21/12/2018
Age/Sex	31/M		Gurgaon	Specimen Type	Tissue
Patient ID	011812210035	Client Code		Collection Date	21/12/2018
Specimen ID	MOLQ/B-1451/18	Ref. Doctor		Report Date	25/12/2018

SURGICAL PATHOLOGY REPORT

Fistula in Anorectal Area

DIAGNOSIS

NON-SPECIFIC INFLAMMATION

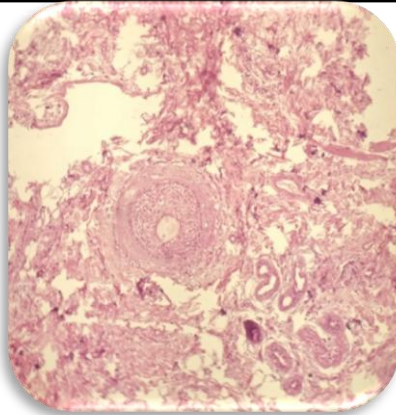

SPECIMEN

Fistula in Anorectal Area

GROSS

Received 3x0.5 cm greyish white tissue piece with skin.

Microscopy

1. Section examined shows squamous epithelial lining with fibrocollagenous tissue, glands, mature adipose cells, multinucleated giant cells and inflammatory cells.
2. No malignant and no granuloma seen.

Note : All biopsy specimen will be stored for 15 (fifteen)days, block and slides for 5(five) years only from the time of receipt at the laboratory. No request ,for any of the above ,will be entertained after the due date.

Reference

- i) Rosai and Ackerman's Surgical Pathology.
- ii) Modern Surgical Pathology.

Gulshan Yadav, MD
Consultant Pathologist