

Patient Name	Mrs. BIMLA DEVI	Client Name	Civil Hospital Sec-10, Gurgaon (HR)	Specimen Received	20/12/2018
Age/Sex	28/F	Client Code		Specimen Type	Tissue
Patient ID	011812200131	Ref. Doctor		Collection Date	20/12/2018
Specimen ID	MOLQ/B-1446/18			Report Date	24/12/2018

SURGICAL PATHOLOGY REPORT

Lipoma lower back.

DIAGNOSIS

KERATIGENOUS CYST

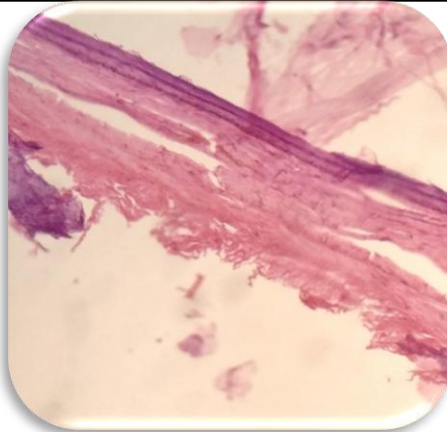

SPECIMEN

Lipoma lower back.

GROSS

Received 3 x 2 cm greyish white tissue piece. Cut section shows necrotic material.

Microscopy

1. Section examined shows with squamous lining epithelium and keratin flakes and hyperkeratosis.
2. No granuloma and no malignant cells seen.

Note : All biopsy specimen will be stored for 15 (fifteen)days, block and slides for 5(five) years only from the time of receipt at the laboratory. No request ,for any of the above ,will be entertained after the due date.

Reference

- i) Rosai and Ackerman's Surgical Pathology.
- ii) Modern Surgical Pathology.

Gulshan Yadav, MD
Consultant Pathologist