**Patient Name** Mrs. SHUGUFTA W/O

**ASHIQ HUSSAIN** 

35/F Age/Sex

011812160034

Patient ID Specimen ID MOLQ/B-1426/18 Client Name **Patients Care Clinical** 

Laboratory, Jammu & Kashmir

**Client Code** Ref. Doctor

LIFE CARE CLI. LAB

Specimen Received Specimen Type

**Collection Date Report Date** 

18/12/2018 Tissue 18/12/2018 22/12/2018

# SURGICAL PATHOLOGY REPORT

**RPOC** 

#### **DIAGNOSIS**

## PRODUCT OF CONCEPTION

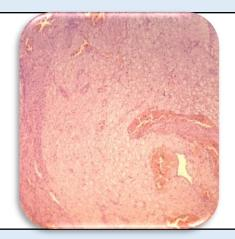

### **SPECIMEN**

**RPOC** 

#### **GROSS**

Received multiple greyish white tissue piece.

### Microscopy

1. Section examined shows trophoblastic cells with decidual cells with blood vessels.

Note: All biopsy specimen will be stored for 15 (fifteen)days, block and slides for 5(five) years only from the time of receipt at the laboratory. No request ,for any of the above ,will be entertained after the due date.

#### Reference

- i) Rosai and Ackerman's Surgical Pathology.
- ii) Modern Surgical Pathology.

Gulshan Yadav, MD **Consultant Pathologist** 

Report generated at MolQ Laboratory, Gurgaon