

Patient Name	Mrs. KIRAN	Client Name	Lifeaid Wellness Centre,	Specimen Received	17/12/2018
Age/Sex	49/F		Gurgaon	Specimen Type	Tissue
Patient ID	011812170237	Client Code	MolQ1476CM	Collection Date	17/12/2018
Specimen ID	MOLQ/B-1413/18	Ref. Doctor		Report Date	20/12/2018

SURGICAL PATHOLOGY REPORT

UTERUS

DIAGNOSIS

LEIOMYOMA

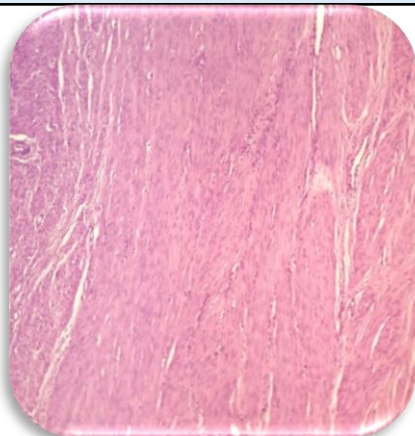

SPECIMEN

Uterus

GROSS

Received 15x11 cm uterus with cervix with large fibroid measuring 10.5 x 9 cms obliterating the endometrial cavity.

Microscopy

Section examined shows

1. Endometrium cavity obliterated.
2. Cervix with mononuclear inflammatory cells.
3. Fibroid with interlacing muscle bundles.

Note : All biopsy specimen will be stored for 15 (fifteen) days, block and slides for 5 (five) years only from the time of receipt at the laboratory. No request ,for any of the above ,will be entertained after the due date.

Reference

- i) Rosai and Ackerman's Surgical Pathology.
- ii) Modern Surgical Pathology.

Gulshan Yadav, MD
Consultant Pathologist