

Patient Name	Master. KUSHAL SHARMA	Client Name	Pushpanjali Hospital	Specimen Received	17/12/2018
Age/Sex	11/M		(Rewari)	Specimen Type	Tissue
Patient ID	011812170220	Client Code	MolQ1789CM	Collection Date	17/12/2018
Specimen ID	MOLQ/B-1416-18	Ref. Doctor	DR PARVEEN	Report Date	21/12/2018

SURGICAL PATHOLOGY REPORT
Submandibular Lymph Node

DIAGNOSIS

REACTIVE LYMPHADENITIS

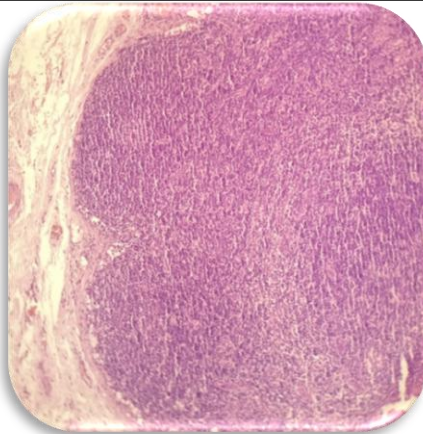

SPECIMEN

Submandibular Lymph Node

GROSSING

Received 1x1cm greyish white tissue piece.

Microscopy

1. Section examined shows capsule with lymphoid follicle having centrocytes, centroblasts, immunoblasts, histiocytes and lymphocytes.
2. Section also shows few mitosis.

Note : All biopsy specimen will be stored for 15 (fifteen) days, block and slides for 5 (five) years only from the time of receipt at the laboratory. No request for any of the above will be entertained after the due date.

Reference

- i) Rosai and Ackerman's Surgical Pathology.
- ii) Modern Surgical Pathology
- iii) Safers, 7th Edition

Gulshan Yadav, MD
Consultant Pathologist