

Patient Name	Mr. PYARELAL	Client Name	Patient Care Diagnostics,	Specimen Received	17/12/2018
Age/Sex	24 YRS /M		Faridabad	Specimen Type	Tissue
Patient ID	011812170200	Client Code	MolQ1774CM	Collection Date	17/12/2018
Specimen ID	MOLQ/B-1417/18	Ref. Doctor	SHRI RAM CH.HOSPITAL	Report Date	20/12/2018

SURGICAL PATHOLOGY REPORT

Fistula in anorectal region

DIAGNOSIS

NON SPECIFIC INFLAMMATION

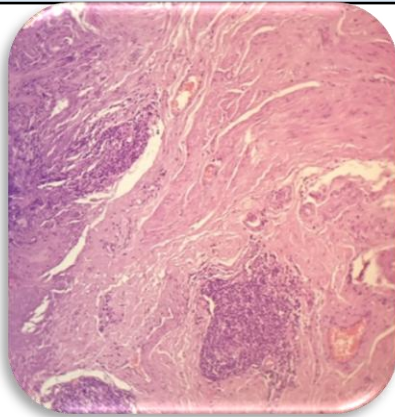

SPECIMEN

Fistula in anorectal region

GROSS

Received three greyish white tissue piece 2x1 cm in aggregate.

Microscopy

1. Section examined shows squamous epithelial lining with fibrocollagenous tissue, glands, mature adipose cells, hair follicle and inflammatory cells.
2. No malignant and no granuloma seen.

Note : All biopsy specimen will be stored for 15 (fifteen)days, block and slides for 5(five) years only from the time of receipt at the laboratory. No request ,for any of the above ,will be entertained after the due date.

Reference

- i) Rosai and Ackerman's Surgical Pathology.
- ii) Modern Surgical Pathology.

Gulshan Yadav, MD
Consultant Pathologist