

Patient Name	Mrs SAIKA MUSHTAQ	Client Name	New Unique Diagnostic Centre	Specimen Received	16/12/2018
Age/Sex	25/F		Jammu & Kashmir	Specimen Type	Tissue
Patient ID	011812150272	Client Code		Collection Date	16/12/2018
Specimen ID	MOLQ/B-1412/18	Ref. Doc	LIFE LINE LAB	Report Date	20/12/2018

SURGICAL PATHOLOGY REPORT

GALL BLADDER.

DIAGNOSIS

CHOLECYSTITIS AND CHOLELITHIASIS.

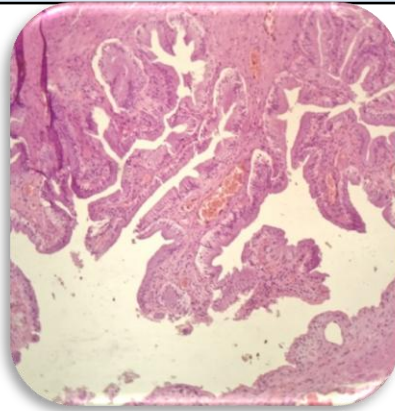

SPECIMEN

Gall Bladder.

GROSS

Received 5x2.5 cm gall bladder. Cut section shows stones.

Microscopy

1. Section examined shows ulcerative mucosa and rokitansky aschoff sinus with fibro collagenous tissue and inflammatory cells .

Note : All biopsy specimen will be stored for 15 (fifteen) days, block and slides for 5 (five) years only from the time of receipt at the laboratory. No request ,for any of the above will be entertained after the due date.

Reference

- i) Rosai and Ackerman's Surgical Pathology.
- ii) Modern Surgical Pathology.

A handwritten signature in black ink, appearing to read 'Gulshan', written over a light blue rectangular background.

**Gulshan Yadav, MD
Consultant Pathologist**