

Patient Name	Mrs. VIDYA	Client Name	Patient Care Diagnostics,	Specimen Received	15/12/2018
Age/Sex	43 Years/Female		Faridabad	Specimen Type	Tissue
Patient ID	011812150220	Client Code	MolQ1774CM	Collection Date	15/12/2018
Specimen ID	MOLQ/B-1409/18	Ref. Doctor	JYOTI HOSPITAL	Report Date	19/12/2018

SURGICAL PATHOLOGY REPORT

UTERUS

DIAGNOSIS

LEIOMYOMA

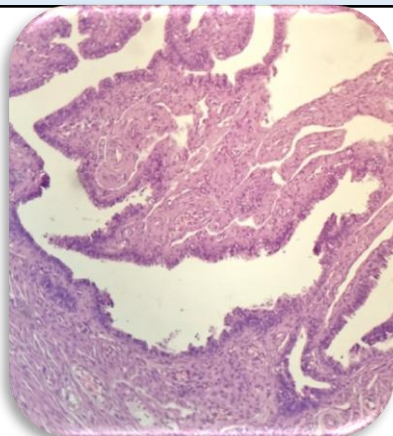

SPECIMEN

Uterus

GROSS

Received 13x10cm uterus with cervix with bilateral adnexa and ovary measuring 3x2 cm, 4x2cm with large fibroid 8x7cm obliterating endometrial cavity .

Microscopy

Section examined shows

1. Fibroid with inter lacing muscle bundles.
2. Cervix with mononuclear inflammatory cells.
3. Ovary with haemorrhagic cyst and tube unremarkable .
4. Other ovary with haemorrhagic cyst with tube unremarkable.

Note : All biopsy specimen will be stored for 15 (fifteen) days, block and slides for 5 (five) years only from the time of receipt at the laboratory. No request ,for any of the above ,will be entertained after the due date.

Reference

- i) Rosai and Ackerman's Surgical Pathology.
- ii) Modern Surgical Pathology.

Gulshan Yadav, MD
Consultant Pathologist