

Patient Name	Mrs. ZARINA	Client Name	Patients Care Clinical Laboratory,	Specimen Received	15/12/2018
Age/Sex	60 YRS /F		Jammu & Kashmir	Specimen Type	Tissue
Patient ID	011812150002	Client Code		Collection Date	15/12/2018
Specimen ID	MOLQ/B-1403/18	Ref. Doctor		Report Date	17/12/2018

SURGICAL PATHOLOGY REPORT

GALL BLADDER.

DIAGNOSIS

CHOLECYSTITIS AND CHOLELITHIASIS.

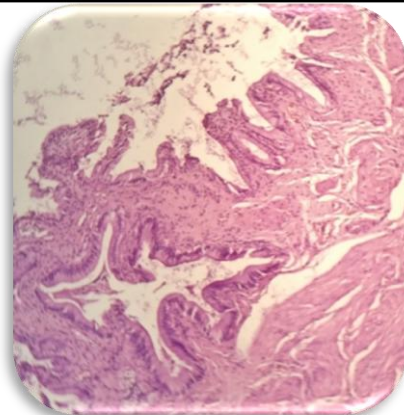

SPECIMEN

Gall Bladder.

GROSS

Received 6.5x2.3cm long gall bladder with tiny stone.

Microscopy

1. Section examined shows ulcerative mucosa and rokitansky aschoff sinus with fibrocollagenous tissue and inflammatory cells .

Note : All biopsy specimen will be stored for 15 (fifteen)days, block and slides for 5(five) years only from the time of receipt at the laboratory. No request ,for any of the above ,will be entertained after the due date.

Reference

- i) Rosai and Ackerman's Surgical Pathology.
- ii) Modern Surgical Pathology.

**Gulshan Yadav, MD
Consultant Pathologist**