

<b>Patient Name</b>	Mr. MOSAMAT JAIMUM	<b>Client Name</b>	Civil Hospital-P, Gurgaon	<b>Specimen Received</b>	14/12/2018
<b>Age/Sex</b>	51/M	<b>Client Code</b>	MolQ1681P	<b>Specimen Type</b>	Tissue
<b>Patient ID</b>	011812140112	<b>Ref. Doctor</b>		<b>Collection Date</b>	14/12/2018
<b>Specimen ID</b>	MOLQ/B-1399-18			<b>Report Date</b>	18/12/2018

## SURGICAL PATHOLOGY REPORT

Lipoma right shoulder.

### DIAGNOSIS

**IMPRESSION**  
**LIPOMA**

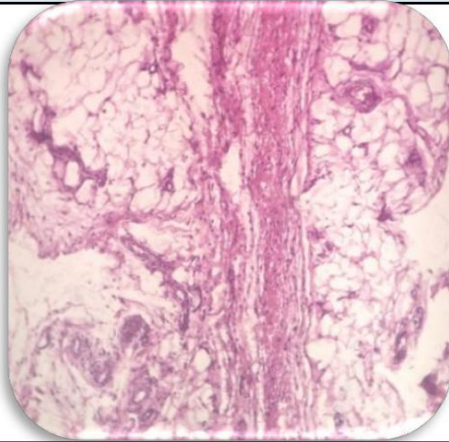

#### SPECIMEN

Lipoma right shoulder

#### GROSSING

Received 5x3.8cm yellowish tissue piece.

#### Microscopy

Section examined shows mature adipose cells and few inflammatory cells.

**Note :** All biopsy specimen will be stored for 15 (fifteen) days, block and slides for 5 (five) years only from the time of receipt at the laboratory. No request for any of the above will be entertained after the due date.

#### Reference

- i) Rosai and Ackerman's Surgical Pathology.
- ii) Modern Surgical Pathology
- iii) Shafers, 7<sup>th</sup> Edition

A handwritten signature in black ink, appearing to read 'Gulshan', written over a light blue rectangular background.

**Gulshan Yadav, MD**  
**Consultant Pathologist**