

Patient Name	Mr. RANJEET KUMAR	Client Name	Polaris Hospital	Specimen Received	13/12/2018
Age/Sex	38 Years/Male		Gurgaon	Specimen Type	Tissue
Patient ID	011812130076	Client Code		Collection Date	13/12/2018
Specimen ID	MOLQ/B-1392/18	Ref. Doctor		Report Date	17/12/2018

SURGICAL PATHOLOGY REPORT

Right Kidney

DIAGNOSIS

DILATED CALCYAL SYSTEM.

Kindly, co-relate with radiological findings for any obstruction.

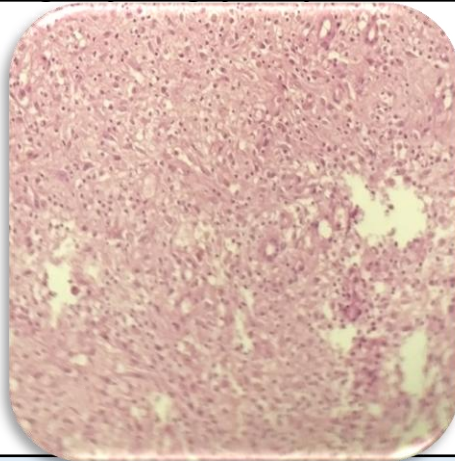

SPECIMEN

Right Kidney

GROSS

Received 14x10x3cm kidney with ureter. Cut section shows dilated calyces system.

Microscopy

Section examine shows

- 1) Upper pole with only few glomerulus with duct inflammatory cells.
- 2) Lower pole with large number of glomerulus with duct, inflammatory cells. No granuloma and no malignant cells seen.
- 3) Mid pole with only dilated few duct and fibro collagenous tissue. No granuloma and no malignant cells seen.
- 4) Ureter insignificant.

Note : All biopsy specimen will be stored for 15 (fifteen)days, block and slides for 5(five) years only from the time of receipt at the laboratory. No request ,for any of the above, will be entertained after the due

- i) Rosai and Ackerman's Surgical Pathology.
- ii) Modern Surgical Pathology.

A handwritten signature in black ink, appearing to read 'Gulshan', written over a light blue rectangular background.

Gulshan Yadav, MD
Consultant Pathologist