

<b>Patient Name</b>	Ms. SHIVANI	<b>Client Name</b>	Care Diagnostics Centre	<b>Specimen Received</b>	12/12/2018
<b>Age/Sex</b>	20/F	<b>Client Code</b>	MolQ1522P	<b>Specimen Type</b>	Tissue
<b>Patient ID</b>	011812120159	<b>Ref. Doctor</b>		<b>Collection Date</b>	12/12/2018
<b>Specimen ID</b>	MOLQ/B-1383/18			<b>Report Date</b>	15/12/2018

## SURGICAL PATHOLOGY REPORT

### GALL BLADDER.

#### DIAGNOSIS

**CHOLECYSTITIS AND CHOLELITHIASIS.**



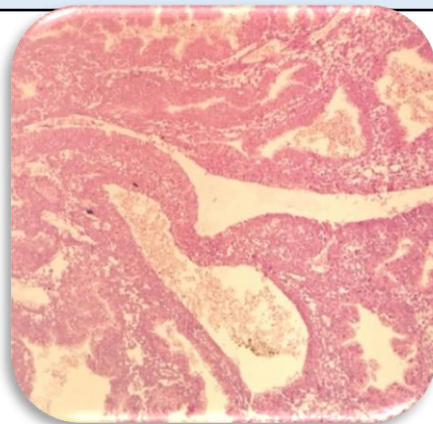

#### SPECIMEN

Gall Bladder.

#### GROSS

Received autolyzed tissue piece 5.2x2.3cm greyish white cut section shows stone .

#### Microscopy

1. Section examined shows autolytic changes with ulcerative mucosa and rokitansky aschoff sinus with fibrocollagenous tissue and inflammatory cells .

**Note :** All biopsy specimen will be stored for 15 (fifteen)days, block and slides for 5(five) years only from the time of receipt at the laboratory. No request ,for any of the above ,will be entertained after the due date.

#### Reference

- i) Rosai and Ackerman's Surgical Pathology.
- ii) Modern Surgical Pathology.

**Gulshan Yadav, MD**  
Consultant Pathologist