

| | | | | | |
|---------------------|---------------------|--------------------|------------------------------|--------------------------|------------|
| Patient Name | Mrs. MITLESH KUMARI | Client Name | Civil Hospital-P, Gurgoan | Specimen Received | 11/12/2018 |
| Age/Sex | 62/F | Client Code | MolQ1681P | Specimen Type | Tissue |
| Patient ID | 011812110185 | Ref. Doctor | DR.SOURABH | Collection Date | 11/12/2018 |
| Specimen ID | MOLQ/B-1372/18 | | | Report Date | 14/12/2018 |

SURGICAL PATHOLOGY REPORT

Sebaceous cyst

DIAGNOSIS

SEBACEOUS CYST

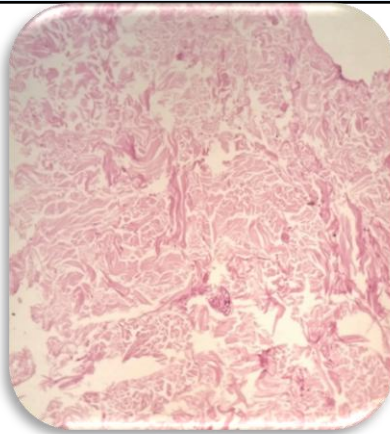

SPECIMEN

Sebaceous cyst

GROSS

Received 4x2.9cm greyish white tissue piece with skin.

Microscopy

1. Section examined shows fibro collagenous tissue keratin flakes and glands
2. No malignant cells and no granuloma seen.

Note : All biopsy specimen will be stored for 15 (fifteen)days, block and slides for 5(five) years only from the time of receipt at the laboratory. No request ,for any of the above ,will be entertained after the due date.

Reference

- i) Rosai and Ackerman's Surgical Pathology.
- ii) Modern Surgical Pathology.

Gulshan Yadav, MD
Consultant Pathologist