

<b>Patient Name</b>	<b>Mrs. SHARMILA W/O VIKRAM</b>	<b>Client Name</b>	Star Path Lab, Rewari	<b>Specimen Received</b>	11/12/2018
<b>Age/Sex</b>	35/F	<b>Client Code</b>	MolQ1553P	<b>Specimen Type</b>	Tissue
<b>Patient ID</b>	011812100256	<b>Ref. Doctor</b>		<b>Collection Date</b>	11/12/2018
<b>Specimen ID</b>	MOLQ/B-1376/18			<b>Report Date</b>	14/12/2018

## SURGICAL PATHOLOGY REPORT

### UTERUS

#### DIAGNOSIS

**LEIOMYOMA**

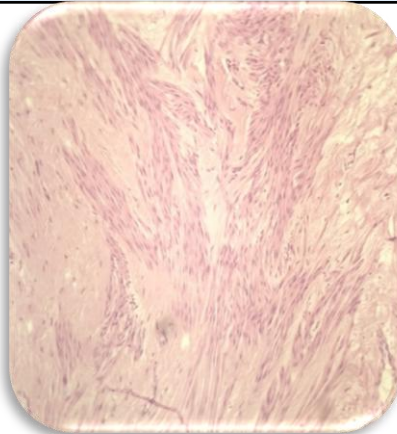

#### SPECIMEN

Uterus

#### GROSS

Received 8x6cm greyish white tissue piece .

#### Microscopy

1. Section examined shows fibroid with inter lacing muscle bundles.
2. No granuloma and no malignant cells seen.

**Note :** All biopsy specimen will be stored for 15 (fifteen)days, block and slides for 5(five) years only from the time of receipt at the laboratory. No request ,for any of the above ,will be entertained after the due date.

#### Reference

- i) Rosai and Ackerman's Surgical Pathology.
- ii) Modern Surgical Pathology.

**Gulshan Yadav, MD**  
**Consultant Pathologist**