

Patient Name	Mr. ROHIT	Client Name	Civil Hospital-P	Specimen Received	11/12/2018
Age/Sex	18/M		Gurgaon	Specimen Type	Tissue
Patient ID	011812110047	Client Code	MolQ1681P	Collection Date	11/12/2018
Specimen ID	MOLQ/B-1374/18	Ref. Doctor		Report Date	13/12/2018

SURGICAL PATHOLOGY REPORT

Umbilical sinus

DIAGNOSIS

CHRONIC NON-SPECIFIC INFLAMMATION.

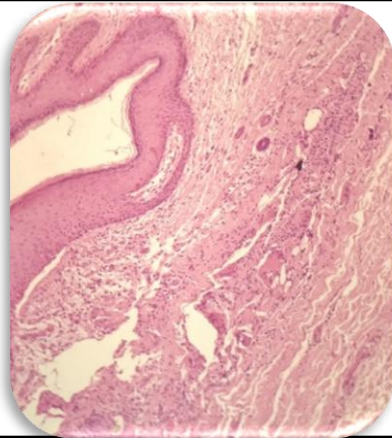

SPECIMEN

Umbilical sinus

GROSS

Received 3x2.2cm long greyish white tissue piece.

Microscopy

- Section examined shows squamous lining epithelial with ulceration. Deeper tissue shows fibrocollagenous tissue with mononuclear inflammatory cells.
- No malignant and no granuloma seen.

Note : All biopsy specimen will be stored for 15 (fifteen)days, block and slides for 5(five) years only from the time of receipt at the laboratory. No request ,for any of the above ,will be entertained after the due date.

Reference

- Rosai and Ackerman's Surgical Pathology.
- Modern Surgical Pathology.

Gulshan Yadav, MD
Consultant Pathologist