

Patient Name	Mr. HILAL AH URPASH	Client Name	Tantray Labs,	Specimen Received	08/12/2018
Age/Sex	40 Years/Male		Jammu & Kashmir	Specimen Type	Tissue
Patient ID	011812090074	Client Code		Collection Date	08/12/2018
Specimen ID	MOLQ/B-1363/18	Ref. Doc	WANI CLINICAL LAB	Report Date	11/12/2018

SURGICAL PATHOLOGY REPORT

GALL BLADDER.

DIAGNOSIS

CHOLECYSTITIS AND CHOLELITHIASIS.

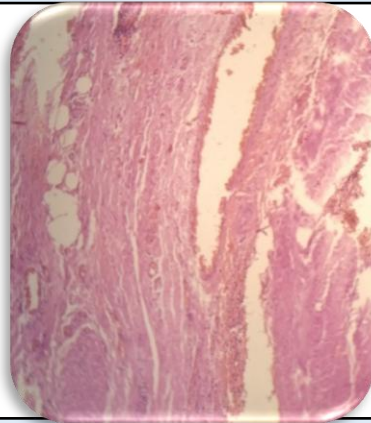

SPECIMEN

Gall Bladder.

GROSS

Received 10x3.4cm long gallbladder. Cut section shows stone.

Microscopy

1. Section examined shows ulcerative mucosa and rokitansky aschoff sinus with fibrocollagenous tissue and inflammatory cells .

Note : All biopsy specimen will be stored for 15 (fifteen) days, block and slides for 5 (five) years only from the time of receipt at the laboratory. No request ,for any of the above will be entertained after the due date.

Reference

- i) Rosai and Ackerman's Surgical Pathology.
- ii) Modern Surgical Pathology.

A handwritten signature in black ink, appearing to read 'Gulshan', written over a light blue rectangular background.

**Gulshan Yadav, MD
Consultant Pathologist**