

Patient Name	Mr. PRADEEP	Client Name	Asian Diagnostic Centre,	Specimen Received	07/12/2018
Age/Sex	20/M		New Delhi	Specimen Type	Tissue
Patient ID	011812070174	Client Code	MolQ1300CW	Collection Date	07/12/2018
Specimen ID	MOLQ/B-1357/18	Ref. Doctor		Report Date	11/12/2018

SURGICAL PATHOLOGY REPORT

Pilonidal sinus track.

DIAGNOSIS

NON-SPECIFIC INFLAMMATION

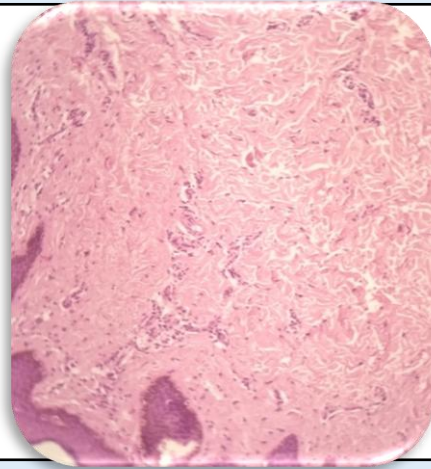

SPECIMEN

Pilonidal sinus track.

GROSS

Received 4x3.2cm greyish white tissue piece with skin.

Microscopy

1. Section examined shows squamous lining epithelial with ulceration, fibrocollagenous tissue, mature adipose cells with few inflammatory cells.

Note : All biopsy specimen will be stored for 15 (fifteen) days, block and slides for 5 (five) years only from the time of receipt at the laboratory. No request, for any of the above, will be entertained after the due date.

Reference

- i) Rosai and Ackerman's Surgical Pathology.
- ii) Modern Surgical Pathology.

A handwritten signature in black ink, appearing to read 'Gulshan', written over a light blue rectangular background.

Gulshan Yadav, MD
Consultant Pathologist