

Patient Name	Mr. PARMANAND-20721	Client Name	Pushpanjali Hospital	Specimen Received	03/12/2018
Age/Sex	85/M		(Rewari)	Specimen Type	Tissue
Patient ID	011812030241	Client Code	MolQ1789CM	Collection Date	03/12/2018
Specimen ID	MOLQ/B-1328/18	Ref. Doctor	DR.KAMAL	Report Date	07/12/2018

SURGICAL PATHOLOGY REPORT

Urinary Bladder Mass

IMPRESSION

DIAGNOSIS

LOW GRADE UROTHELIAL CARCINOMA

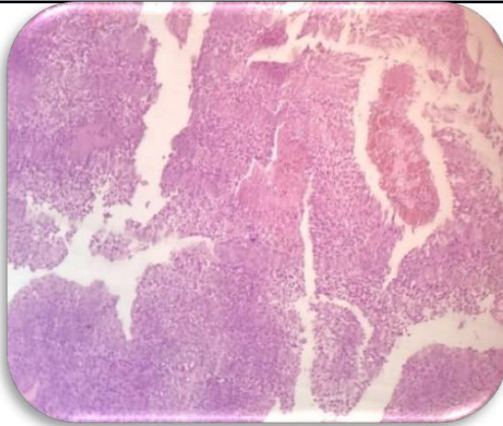

SPECIMEN

Urinary Bladder Mass

GROSS

Received multiple greyish white tissue piece.

Microscopy

Histologic Type: Urothelial (Transitional Cell) Carcinoma.
Low Grade.

Tumor Configuration: Solid / Nodule.

Adequacy of Material for determining : Muscularis Propria(Detrusor Muscle).
Muscularis Propria Invasion: : Invaded.

Lymph vascular Invasion: Not Identified.

Microscopic extent of tumor: Tumor invades subepithelial connective tissue (lamina propria).

Note : All biopsy specimen will be stored for 15 (fifteen)days, block and slides for 5(five) years only from the time of receipt at the laboratory.
No request ,for any of the above ,will be entertained after the due date.

Reference

- i) Rosai and Ackerman's Surgical Pathology.
- ii) Modern Surgical Pathology.

Gulshan Yadav, MD
Consultant Pathologist