

Patient Name	Mrs. BABLI	Client Name	Lifeaid Wellness Centre	Specimen Received	05/12/2018
Age/Sex	43/F		Gurgaon	Specimen Type	Tissue
Patient ID	011812050271	Client Code	MolQ1476CM	Collection Date	05/12/2018
Specimen ID	MOLQ/B-1346/18	Ref. Doctor		Report Date	07/12/2018

SURGICAL PATHOLOGY REPORT

UTERUS

DIAGNOSIS

CHRONIC CERVICITIS

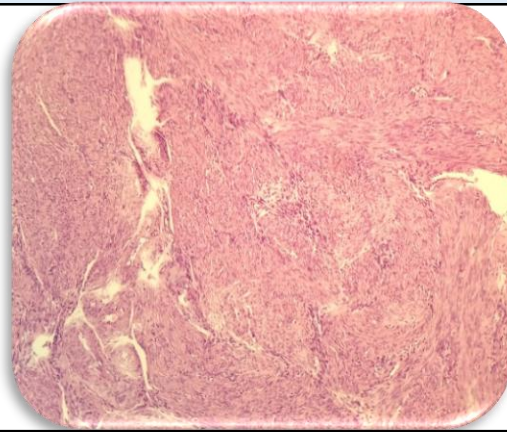

SPECIMEN

Uterus

GROSS

Received 6.5x4.2cm long uterus with cervix all ready cut open .

Microscopy


Section examined shows

1. Endometrium with proliferative phase.
2. Myometrium with muscle bundle.
3. Cervix with mononuclear inflammatory

Note : All biopsy specimen will be stored for 15 (fifteen)days, block and slides for 5(five) years only from the time of receipt at the laboratory. No request ,for any of the above ,will be entertained after the due date.

Reference

- i) Rosai and Ackerman's Surgical Pathology.
- ii) Modern Surgical Pathology.


Gulshan Yadav, MD
Consultant Pathologist