

Patient Name	Mrs. CHOTI	Client Name	Civil Hospital-P	Specimen Received	05/12/2018
Age/Sex	65/F		Gurgaon	Specimen Type	Tissue
Patient ID	011812050192	Client Code	MolQ1681P	Collection Date	05/12/2018
Specimen ID	MOLQ/B-1342-18	Ref. Doctor	DR AMANDEEP SARAN	Report Date	07/12/2018

SURGICAL PATHOLOGY REPORT

GALL BLADDER.

DIAGNOSIS

CHOLECYSTITIS AND CHOLELITHIASIS.

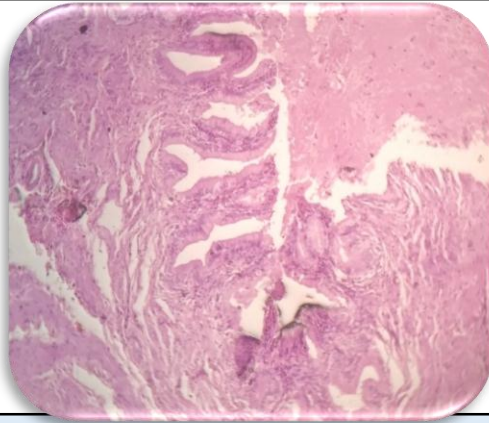

SPECIMEN

Gall Bladder.

GROSS

Received 6.2x3.2cm long gall bladder.

Microscopy

1. Section examined shows ulcerative mucosa and Rokitansky-Aschoff sinuses with fibrocollagenous tissue.

Note : All biopsy specimen will be stored for 15 (fifteen) days, block and slides for 5 (five) years only from the time of receipt at the laboratory. No request, for any of the above, will be entertained after the due date.

Reference

- i) Rosai and Ackerman's Surgical Pathology.
- ii) Modern Surgical Pathology.

Gulshan Yadav, MD
Consultant Pathologist