

<b>Patient Name</b>	<b>Mr. PARMANAND-20721</b>	<b>Client Name</b>	Pushpanjali Hospital	<b>Specimen Received</b>	03/12/2018
<b>Age/Sex</b>	85/M		(Rewari)	<b>Specimen Type</b>	Tissue
<b>Patient ID</b>	011812030241	<b>Client Code</b>	MolQ1789CM	<b>Collection Date</b>	03/12/2018
<b>Specimen ID</b>	MOLQ/B-1328/18	<b>Ref. Doctor</b>	DR.KAMAL	<b>Report Date</b>	07/12/2018

**SURGICAL PATHOLOGY REPORT**  
**Urinary Bladder Mass**

**DIAGNOSIS**

**LOW GRADE UROTHELIAL CARCINOMA**

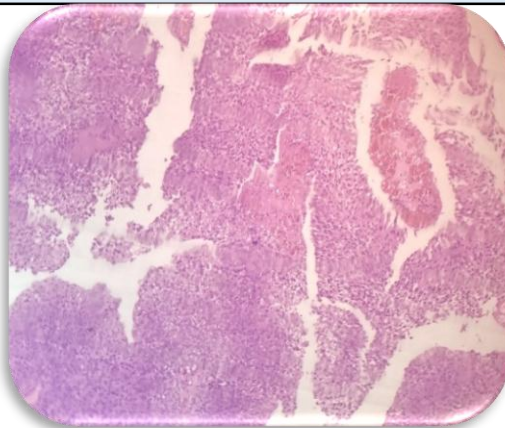

**SPECIMEN**

Urinary Bladder Mass

**GROSS**

Received multiple greyish white tissue piece.

**Microscopy**

Histologic Type:

Urothelial (Transitional Cell) Carcinoma.

Tumor Configuration:

Low Grade.  
Solid / Nodule.

Adequacy of Material for determining :  
Muscularis Propria Invasion:

Muscularis Propria (Detrusor Muscle).  
Invaded.

Lymph vascular Invasion:

Not Identified.

Microscopic extent of tumor:

Tumor not invade subepithelial connective tissue (lamina propria).  
Muscularis propria is invaded.

**Note :** All biopsy specimen will be stored for 15 (fifteen)days, block and slides for 5(five) years only from the time of receipt at the laboratory.  
No request ,for any of the above ,will be entertained after the due date.

**Reference**

- i) Rosai and Ackerman's Surgical Pathology.
- ii) Modern Surgical Pathology.

**Gulshan Yadav, MD**  
**Consultant Pathologist**