

Patient Name	Master. DEEPAK	Client Name	Vedic Hospital, Gurgaon	Specimen Received	03/12/2018
Age/Sex	4/M	Client Code	MolQ1492CM	Specimen Type	Tissue
Patient ID	011812030205	Ref. Doctor		Collection Date	03/12/2018
Specimen ID	MOLQ/B-1333/18			Report Date	06/12/2018

SURGICAL PATHOLOGY REPORT

Hydrocele

DIAGNOSIS

HYDROCELE

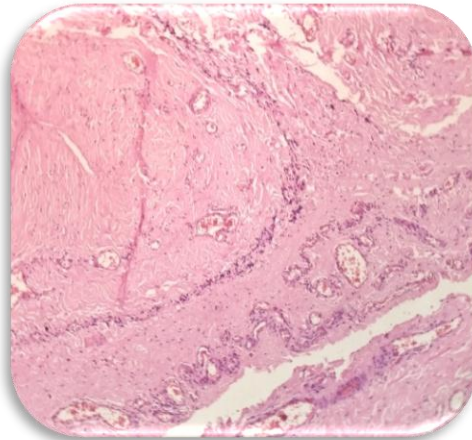

SPECIMEN

Hydrocele

GROSS

Received 1x1cm greyish white tissue piece.

Microscopy

1. Section examined shows fibrocollagenous tissue with lining epithelium having cuboidal cells and blood vessels.
2. No granuloma and no malignant cells seen.

Note : All biopsy specimen will be stored for 15 (fifteen) days, block and slides for 5 (five) years (at the laboratory. No request for any of the above, will be entertained after the due date.

Reference

- i) Rosai and Ackerman's Surgical Pathology.
- ii) Modern Surgical Pathology.

Gulshan
Gulshan Yadav, MD
Consultant Pathologist