

Patient Name	Mrs. KAMLA DEVI	Client Name	Yadav Lab-B	Specimen Received	02/12/2018
Age/Sex	48/F		Alwar	Specimen Type	Tissue
Patient ID	011812020117	Client Code	MOLQ1095CM	Collection Date	02/12/2018
Specimen ID	MOLQ/B-1326/18	Ref. Doctor	DR V P YADAV	Report Date	06/12/2018

SURGICAL PATHOLOGY REPORT

UTERUS

DIAGNOSIS

CHRONIC CERVICITIS

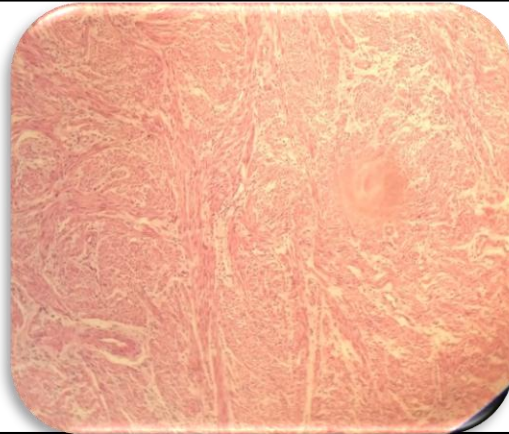

SPECIMEN

Uterus

GROSS

Received 7x4 cm long uterus with cervix.

Microscopy

Section examined shows

1. Endometrium with atrophic changes
2. Myometrium with muscle bundles
3. Cervix with mononuclear inflammatory cells

Note : All biopsy specimen will be stored for 15 (fifteen) days, block and slides for 5 (five) years only from the time of receipt at the laboratory. No request ,for any of the above ,will be entertained after the due date.

Reference

- i) Rosai and Ackerman's Surgical Pathology.
- ii) Modern Surgical Pathology.

Gulshan Yadav, MD
Consultant Pathologist