

Patient Name	Mr. JAI PARKASH-20646	Client Name	Pushpanjali Hospital	Specimen Received	01/12/2018
Age/Sex	25/M		(Rewari)	Specimen Type	Tissue
Patient ID	011812010226	Client Code	MolQ1789CM	Collection Date	01/12/2018
Specimen ID	MOLQ/B-1323/18	Ref. Doctor	DR KULDEEP	Report Date	06/12/2018

SURGICAL PATHOLOGY REPORT

APPENDIX.

DIAGNOSIS

ACUTE APPENDICITIS.

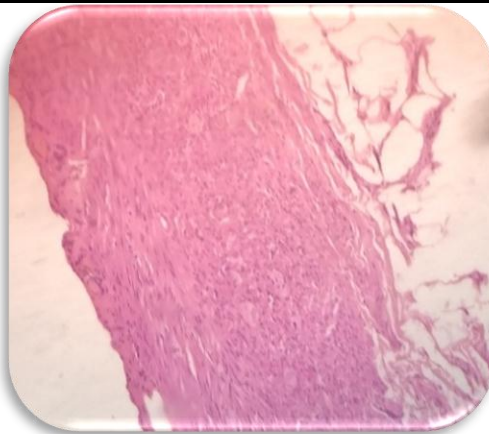

SPECIMEN

Appendix.

GROSS

Received 6.2x0.3 cm long appendix. Cut section shows feco-lith.

Microscopy

1. Section examined shows lymphoid follicles with ulcerative mucosa.
2. Deeper tissue shows inflammatory cells.

Note : All biopsy specimen will be stored for 15 (fifteen) days, block and slides for 5 (five) years only from the time of receipt at the laboratory. No request, for any of the above, will be entertained after the due date.

Reference

- i) Rosai and Ackerman's Surgical Pathology.
- ii) Modern Surgical Pathology.

Gulshan Yadav, MD
Consultant Pathologist