

Patient Name	Mrs. ROSHNI DEVI	Client Name	Pushpanjali Hospital	Specimen Received	30/11/2018
Age/Sex	54/F		(Rewari)	Specimen Type	Tissue
Patient ID	011811300171	Client Code	MolQ1789CM	Collection Date	30/11/2018
Specimen ID	MOLQ/B-1314/18	Ref. Doc.	DR.KULDEEP	Report Date	05/12/2018

SURGICAL PATHOLOGY REPORT

GALL BLADDER.

DIAGNOSIS

CHOLECYSTITIS AND CHOLELITHIASIS.

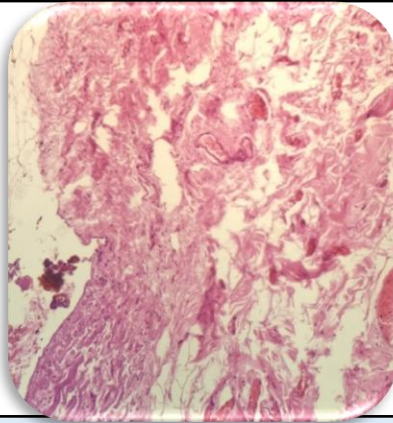

SPECIMEN

Gall Bladder.

GROSS

Received 6.5x2.8 cm long gall bladder. Cut section shows stones.

Microscopy

1. Section examined shows ulcerative mucosa and Rokitansky-Aschoff sinuses with fibrocollagenous tissue.

Note : All biopsy specimen will be stored for 15 (fifteen) days, block and slides for 5 (five) years only from the time of receipt at the laboratory. No request, for any of the above, will be entertained after the due date.

Reference

- i) Rosai and Ackerman's Surgical Pathology.
- ii) Modern Surgical Pathology.

**Gulshan Yadav, MD
Consultant Pathologist**