

Patient Name	Mr. MOKHTAR RAY	Client Name	Civil Hospital-P	Specimen Received	30/11/2018
Age/Sex	32/M		Gurgaon	Specimen Type	Tissue
Patient ID	011811300113	Client Code	MolQ1681P	Collection Date	30/09/2018
Specimen ID	MOLQ/B-1311/18	Ref. Doctor	DR.SAURABH BANSAL	Report Date	04/11/2018

SURGICAL PATHOLOGY REPORT

Lipoma (Back)

DIAGNOSIS

FIBROLIPOMA

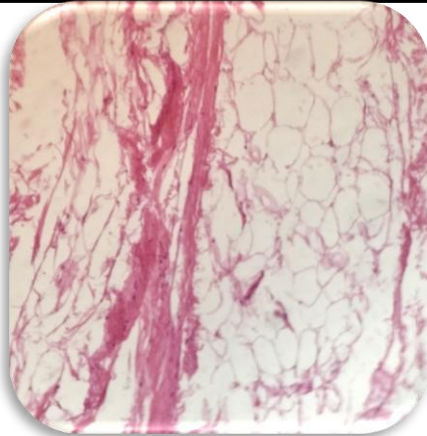

SPECIMEN

Lipoma (Back)

GROSS

Received 5x6 cm yellowish tissue piece.

Microscopy

- Section examined shows mature adipose cells with fibrocollagenous tissue and few inflammatory cells.

Note : All biopsy specimen will be stored for 15 (fifteen) days, block and slides for 5 (five) years only from the time of receipt at the laboratory. No request, for any of the above, will be entertained after the due date.

Reference

- Rosai and Ackerman's Surgical Pathology.
- Modern Surgical Pathology.

A handwritten signature in black ink, appearing to read 'Gulshan', written over a light blue rectangular background.

Gulshan Yadav, MD
Consultant Pathologist