

Patient Name	Mrs. HARISH BALA	Client Name	Pushpanjali Hospital (Rewari)	Specimen Received	30/11/2018
Age/Sex	43/F	Client Code	MolQ1789CM	Specimen Type	Tissue
Patient ID	011811300183	Ref. Doctor	DR KIRAN	Collection Date	30/11/2018
Specimen ID	MOLQ/B-1318/18			Report Date	03/12/2018

SURGICAL PATHOLOGY REPORT

UTERUS

DIAGNOSIS

LEIOMYOMA

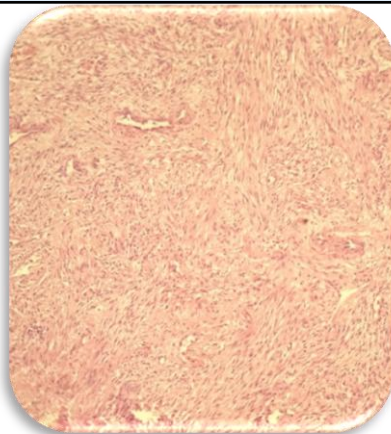

SPECIMEN

Uterus

GROSS

Received 10.5x5.3cm uterus with cervix and ovary measuring 4x4.2cm with bilateral tube. Cut section shows fibroid measuring 4x3.2cm.

Microscopy

Section examined shows

1. Endometrial with proliferative phase.
2. Myometrium with muscle bundle.
3. Cervix with mononuclear inflammatory cells.
4. Fibroid with interlacing muscle bundles.
5. Ovary with simple cyst and tube unremarkable.

Note : All biopsy specimen will be stored for 15 (fifteen) days, block and slides for 5 (five) years only from the time of receipt at the laboratory. No request, for any of the above, will be entertained after the due date

Reference

- i) Rosai and Ackerman's Surgical Pathology.
- ii) Modern Surgical Pathology.

Gulshan Yadav, MD
Consultant Pathologist