

<b>Patient Name</b>	Mr. SHAMIM	<b>Client Name</b>	Arban Hospital	<b>Specimen Received</b>	29/11/2018
<b>Age/Sex</b>	30/M	<b>Client Code</b>	MolQ1684P	<b>Specimen Type</b>	Tissue
<b>Patient ID</b>	011811290239	<b>Ref. Doctor</b>		<b>Collection Date</b>	29/11/2018
<b>Specimen ID</b>	MOLQ/B-1308/18			<b>Report Date</b>	03/12/2018

**SURGICAL PATHOLOGY REPORT**

**GALL BLADDER.**

**DIAGNOSIS**

**CHOLECYSTITIS AND CHOLELITHIASIS.**

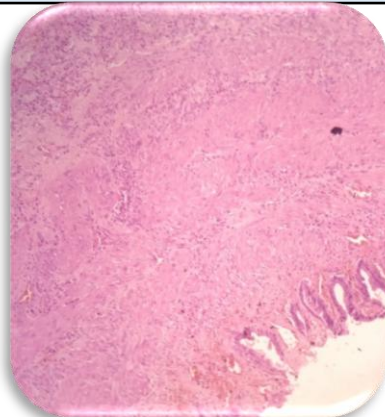

**SPECIMEN**

Gall Bladder.

**GROSS**

Received 4x2.8cm tissue piece with stone .

**Microscopy**

1. Section examined shows ulcerative mucosa and Rokitansky-Aschoff sinuses with fibrocollagenous tissue.

**Note :** All biopsy specimen will be stored for 15 (fifteen) days, block and slides for 5 (five) years only from the time of receipt at the laboratory. No request ,for any of the above ,will be entertained after the due date.

**Reference**

- i) Rosai and Ackerman's Surgical Pathology.
- ii) Modern Surgical Pathology.

**Gulshan Yadav, MD  
Consultant Pathologist**