

Patient Name	Mr. SUJJAN SINGH-	Client Name	Pushpanjali Hospital,	Specimen Received	29/11/2018
Age/Sex	60/M		(Rewari)	Specimen Type	Tissue
Patient ID	011811290230	Client Code	MolQ1789CM	Collection Date	29/11/2018
Specimen ID	MOLQ/B-1307/18	Ref. Doctor		Report Date	03/12/2018

SURGICAL PATHOLOGY REPORT

Growth of right 3rd toe.

DIAGNOSIS

BENIGN HYPERKERATOTIC LESION

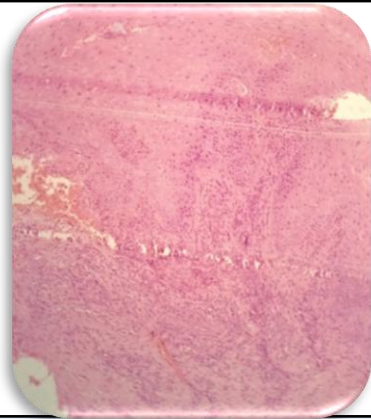

SPECIMEN

Growth of right 3rd toe.

GROSS

Received multiple tiny tissue piece.

Microscopy

- Section examined shows squamous lining with parakeratosis and hyperkeratosis. Deeper tissue shows fibrocollagenous cells with blood vessels and inflammatory cells.

Note : All biopsy specimen will be stored for 15 (fifteen)days, block and slides for 5(five) years only from the time of receipt at the laboratory. No request ,for any of the above ,will be entertained after the due date.

Reference

- Rosai and Ackerman's Surgical Pathology.
- Modern Surgical Pathology.

**Gulshan Yadav, MD
Consultant Pathologist**