

Patient Name	Mrs. SUCHETA W/O NARESH	Client Name	Women Pride Healthcare	Specimen Received	29/11/2018
Age/Sex	48/F	Client Code	MolQ1709CM	Specimen Type	Tissue
Patient ID	011811280267	Ref. Doctor		Collection Date	29/11/2018
Specimen ID	MOLQ/B-1304/18			Report Date	03/12/2018

SURGICAL PATHOLOGY REPORT

UTERUS

DIAGNOSIS

LEIOMYOMA

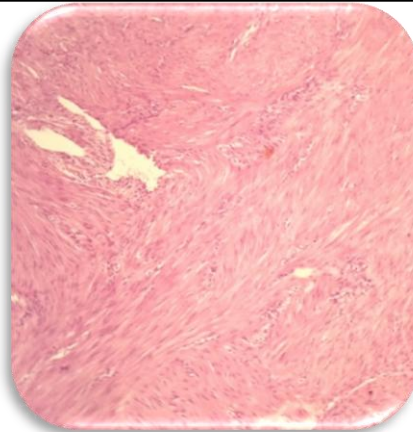

SPECIMEN

Uterus

GROSS

Received 12x5.6cm uterus with cervix with fibroids measuring 3x3cm and 6x5.2cm.

Microscopy

1. Section examined shows
2. Endometrium with proliferative phase.
3. Myometrium with superficial adenomyosis.
4. Cervix with mononuclear inflammatory cells.
5. Fibroid with interlacing muscle bundle.

Note : All biopsy specimen will be stored for 15 (fifteen) days, block and slides for 5 (five) years only from the time of receipt at the laboratory. No request, for any of the above, will be entertained after the due date.

Reference

- i) Rosai and Ackerman's Surgical Pathology.
- ii) Modern Surgical Pathology.

Gulshan Yadav, MD
Consultant Pathologist