

Patient Name	Mr. Rahul	Client Name	Pushpanjali Hospital (Rewari)	Specimen Received	28/11/2018
Age/Sex	27/M	Client Code	MolQ1789CM	Specimen Type	Tissue
Patient ID	011811280217	Ref. Doctor	DR KULDEEP	Collection Date	28/11/2018
Specimen ID	MOLQ/B-1297/18			Report Date	03/12/2018

SURGICAL PATHOLOGY REPORT

Appendix

DIAGNOSIS

ACUTE APPENDICITIS.

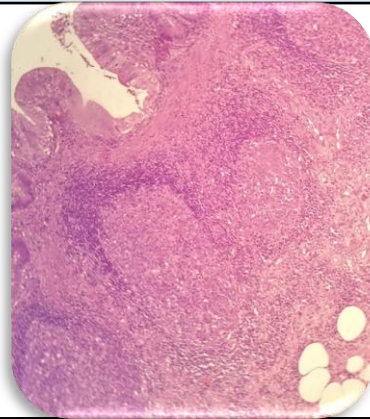

SPECIMEN

Appendix

GROSS

Received 7.2x1.3cm long appendix. Cut section shows fecolith .

Microscopy

1. Section examined shows lymphoid follicles with ulcerative mucosa.
2. Deeper tissue shows inflammatory cells.

Note : All biopsy specimen will be stored for 15 (fifteen)days, block and slides for 5(five) years only from the time of receipt at the laboratory. No request ,for any of the above ,will be entertained after the due date.

Reference

- i) Rosai and Ackerman's Surgical Pathology.
- ii) Modern Surgical Pathology.

Gulshan Yadav, MD
Consultant Pathologist