

Patient Name	Mr. BHOOP SINGH	Client Name	Patient Care Diagnostics,	Specimen Received	28/11/2018
Age/Sex	62/M		Faridabad	Specimen Type	Tissue
Patient ID	011811280198	Client Code	MolQ1774CM	Collection Date	28/11/2018
Specimen ID	MOLQ/B-1301/18	Ref. Doctor	OM HOSPITAL	Report Date	03/12/2018

SURGICAL PATHOLOGY REPORT

Dermoid cyst

DIAGNOSIS

BENIGN MESENCHYMAL LESION

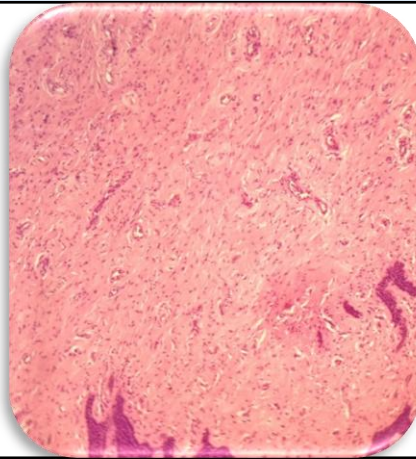

SPECIMEN

Dermoid cyst

GROSS

Received multiple greyish white tissue piece measuring 2x1cm

Microscopy

1. Section examined shows squamous lining epithelial with round nucleus.
2. Deeper tissue shows fibrocollagenous cells, nerve bundles and large number of small blood vessels.

Note : All biopsy specimen will be stored for 15 (fifteen) days, block and slides for 5 (five) years only from the time of receipt at the laboratory. No request, for any of the above, will be entertained after the due date.

Reference

- i) Rosai and Ackerman's Surgical Pathology.
- ii) Modern Surgical Pathology.

Gulshan Yadav, MD
Consultant Pathologist