

Patient Name	EQAS SAMPLE	Client Name	Walk-in	Specimen Received	24/11/2018
Age/Sex	40/M	Client Code		Specimen Type	Tissue
Patient ID	011811240050	Ref. Doctor		Collection Date	24/11/2018
Specimen ID	MOLQ/B-1334-18			Report Date	03/12/2018

SURGICAL PATHOLOGY REPORT

Tumor in the Right Lobe of Liver

DIAGNOSIS

HEMANGIOMA OF LIVER, CAVERNOUS TYPE.



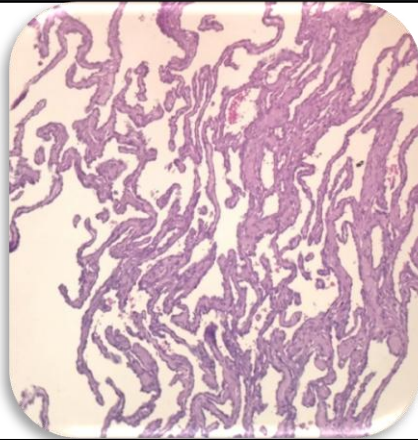

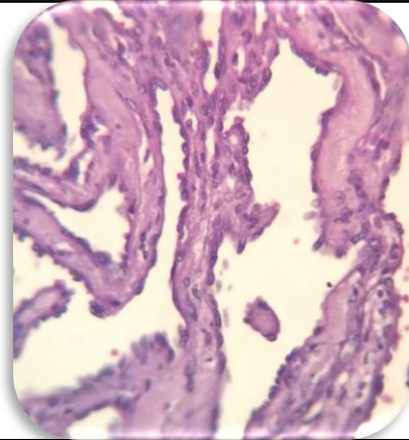

SPECIMEN

Tumor in the Right Lobe of Liver

GROSSING

Received 2.2 x 1.9 x 0.4 cm greyish white tissue piece.

Microscopy

1. Section show presence of an encapsulated vascular neoplasm with presence of large channels lined by plump endothelial cells and thin fibro-vascular septae at the periphery.
2. Interseptal stroma shows fibro-collagenous deposition towards center of the lesion and presence of large areas of necrosis.
3. Liver tissue is identified.
4. No definitive evidence of atypia is seen.

Note : All biopsy specimen will be stored for 15 (fifteen) days, block and slides for 5 (five) years only from the time of receipt at the laboratory. No request for any of the above will be entertained after the due date.

Reference

- i) Rosai and Ackerman's Surgical Pathology.
- ii) Modern Surgical Pathology

Gulshan Yadav, MD
Consultant Pathologist