

<b>Patient Name</b>	Mrs. SANGEETA	<b>Client Name</b>	Brijanand Path Lab	<b>Specimen Received</b>	28/11/2018
<b>Age/Sex</b>	33/F			<b>Specimen Type</b>	Tissue
<b>Patient ID</b>	011811280111	<b>Client Code</b>	MOLQ1133CM	<b>Collection Date</b>	28/11/2018
<b>Specimen ID</b>	MOLQ/B-1300/18	<b>Ref. Doc</b>		<b>Report Date</b>	01/12/2018

## SURGICAL PATHOLOGY REPORT

### Ganglion cyst

#### DIAGNOSIS

**GANGLION**

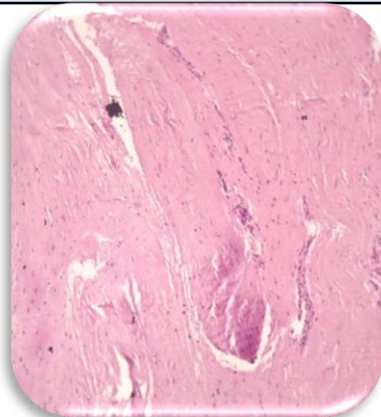

#### SPECIMEN

Ganglion cyst

#### GROSS

Received 3.1x2.2cm cystic tissue piece. Cut section shows mucoid material.

#### Microscopy

1. Section examined shows nerve bundles with mucoid material.
2. No malignant cells and no granuloma seen.

**Note :** All biopsy specimen will be stored for 15 (fifteen)days, block and slides for 5(five) years only from the time of receipt at the laboratory. No request ,for any of the above ,will be entertained after the due date.

#### Reference

- i) Rosai and Ackerman's Surgical Pathology.
- ii) Modern Surgical Pathology.

**Gulshan Yadav, MD**  
Consultant Pathologist