

Patient Name	Mrs. CHANDER KALA	Client Name	Pushpanjali Hospital (Rewari)	Specimen Received	27/11/2018
Age/Sex	68 Years/Female	Client Code	MolQ1789CM	Specimen Type	Tissue
Patient ID	011811270236	Ref. Doctor	DR KULDEEP	Collection Date	27/10/2018
Specimen ID	MOLQ/B-1290/18			Report Date	29/10/2018

SURGICAL PATHOLOGY REPORT

Hemorrhoid

DIAGNOSIS

HEMORRHOIDS.

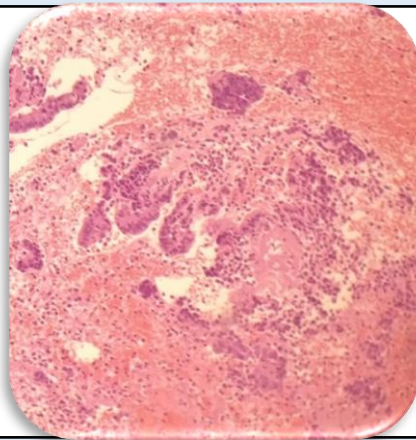

SPECIMEN

Hemorrhoid

GROSS

Received two greyish white tissue piece measuring 1x1cm .

Microscopy

- Section examined shows submucosal glands, fibro collagenous tissue with blood vessels.No granuloma and no malignant cells seen.

Note : All biopsy specimen will be stored for 15 (fifteen)days, block and slides for 5(five) years only from the time of receipt at the laboratory. No request ,for any of the above ,will be entertained after the due date.

Reference

- Rosai and Ackerman's Surgical Pathology.
- Modern Surgical Pathology.

Gulshan Yadav, MD
Consultant Pathologist