

<b>Patient Name</b>	<b>Mrs. LATA</b>	<b>Client Name</b>	Brijanand Path Lab	<b>Specimen Received</b>	27/11/2018
<b>Age/Sex</b>	38 Years/Female			<b>Specimen Type</b>	Tissue
<b>Patient ID</b>	011811270020	<b>Client Code</b>	MOLQ1133CM	<b>Collection Date</b>	27/11/2018
<b>Specimen ID</b>	MOLQ/B-1288/18	<b>Ref. Doctor</b>		<b>Report Date</b>	01/12/2018

## SURGICAL PATHOLOGY REPORT

### Lipomatous mass in the forearm

#### DIAGNOSIS

**LIPOMA**

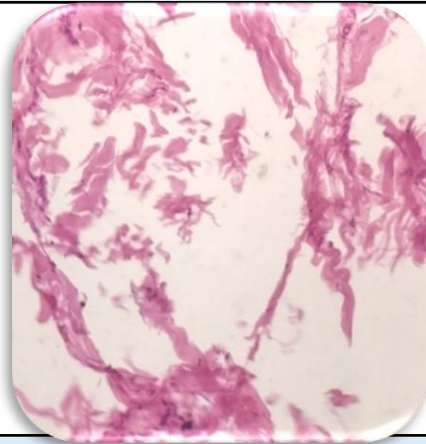

#### SPECIMEN

Lipomatous mass in the forearm

#### GROSS

Received multiple yellowish tissue piece. E/Half

#### Microscopy

Section examined shows mature adipose cells, fibrocollagenous tissue and inflammatory cells.

**Note :** All biopsy specimen will be stored for 15 (fifteen) days, block and slides for 5 (five) years only from the time of receipt at the laboratory. No request, for any of the above, will be entertained after the due date.

#### Reference

- i) Rosai and Ackerman's Surgical Pathology.
- ii) Modern Surgical Pathology.

**Gulshan Yadav, MD**  
Consultant Pathologist