

Patient Name	Mrs. ANJU W/O BHUPENDER	Client Name	Women Pride Healthcare,	Specimen Received	26/11/2018
Age/Sex	35/F		Rewari	Specimen Type	Tissue
Patient ID	011811260224	Client Code	MolQ1709CM	Collection Date	27/11/2018
Specimen ID	MOLQ/B-1287/18	Ref. Doctor		Report Date	01/11/2018

SURGICAL PATHOLOGY REPORT

Ovarian cyst

DIAGNOSIS

SIMPLE OVARIAN CYST

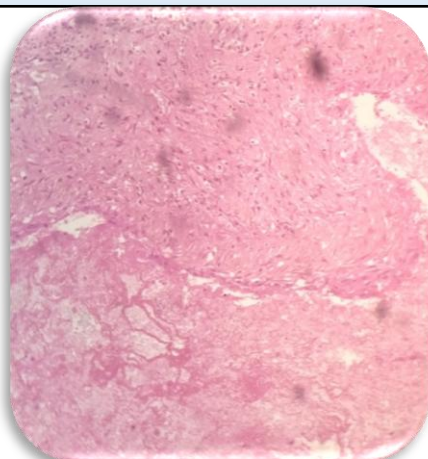

SPECIMEN

Ovarian cyst

GROSS

Received 2.5x2.6 cystic tissue piece

Microscopy

1. Section examined shows ovarian tissue with RBCs

Note : All biopsy specimen will be stored for 15 (fifteen) days, block and slides for 5 (five) years only from the time of receipt at the laboratory. No request, for any of the above, will be entertained after the due date.

Reference

- i) Rosai and Ackerman's Surgical Pathology.
- ii) Modern Surgical Pathology.

A handwritten signature in black ink, appearing to read 'Gulshan', written over a light blue rectangular background.

Gulshan Yadav, MD
Consultant Pathologist