

Patient Name	Mrs. SAROJ	Client Name	Arban Hospital,	Specimen Received	23/10/2018
Age/Sex	52/F		Nuh	Specimen Type	Tissue
Patient ID	011811230016	Client Code	MolQ1684P	Collection Date	23/10/2018
Specimen ID	MOLQ/B-1265-18	Ref. Doctor		Report Date	30/10/2018

SURGICAL PATHOLOGY REPORT

Modified Radical Mastectomy (MRM) Right Breast upto Level II clearance

DIAGNOSIS

Ki-67 Receptor- Positive

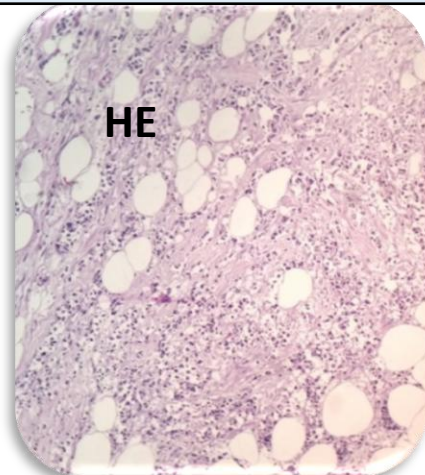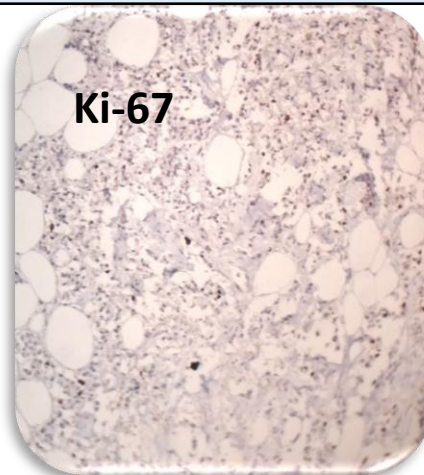

Microscopic Findings:

Ki-67 Receptor

% Cells immunoreactive -30%

Intensity-++

Internal control-Positive

Interpretation-Positive

SPECIMEN

Modified Radical Mastectomy (MRM) Right Breast upto Level II clearance.

Gulshan Yadav, MD
Consultant Pathologist

Reference

- i) Rosai and Ackerman's Surgical Pathology.
- ii) Modern Surgical Pathology.