

Patient Name	Mrs. VED DEVI-20112	Client Name	Pushpanjali Hospital	Specimen Received	24/11/2018
Age/Sex	50/F		(Rewari)	Specimen Type	Tissue
Patient ID	011811240184	Client Code	MolQ1789CM	Collection Date	24/11/2018
Specimen ID	MOLQ/B-1283/18	Ref. Doctor	DR KIRAN	Report Date	28/11/2018

SURGICAL PATHOLOGY REPORT

UTERUS

DIAGNOSIS

LEIOMYOMA

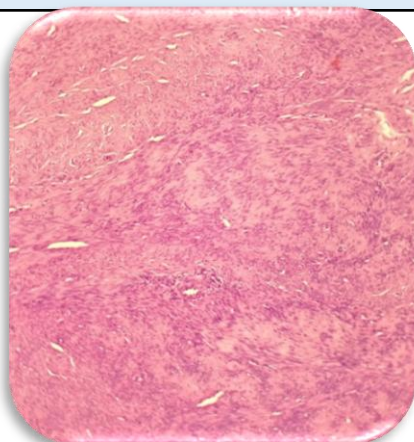

SPECIMEN

Uterus

GROSS

Received 11x3.8cm uterus with cervix. Cut section shows fibroid 2x2cm with obliterating endometrial cavity.

Microscopy

Section examined shows

1. Endometrium with obliterating the endometrial cavity .
2. Cervix with mononuclear inflammatory cells.
3. Fibroid with interlacing muscle bundle.

Note : All biopsy specimen will be stored for 15 (fifteen)days, block and slides for 5(five) years only from the time of receipt at the laboratory. No request ,for any of the above ,will be entertained after the due date.

Reference

- i) Rosai and Ackerman's Surgical Pathology.
- ii) Modern Surgical Pathology.

Gulshan Yadav, MD
Consultant Pathologist