

Patient Name	Mr. SUSHIL KUMAR	Client Name	Chirag Diagnostics,	Specimen Received	24/11/2018
Age/Sex	35/M		Gurgaon	Specimen Type	Tissue
Patient ID	011811240130	Client Code	MolQ1214CM	Collection Date	24/11/2018
Specimen ID	MOLQ/B-1282-18	Ref. Doctor		Report Date	29/11/2018

SURGICAL PATHOLOGY REPORT

**Container (1) EBLB Endobronchial biopsy.
Container (2) TBLB Transbronchial biopsy.**

DIAGNOSIS

NON SPECIFIC INFLAMMATION

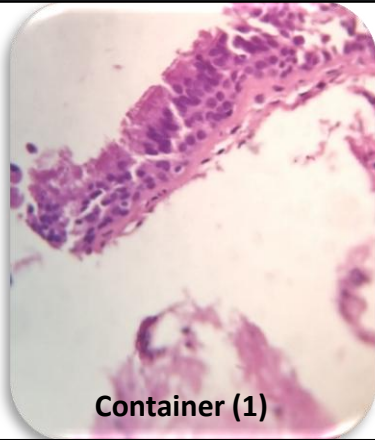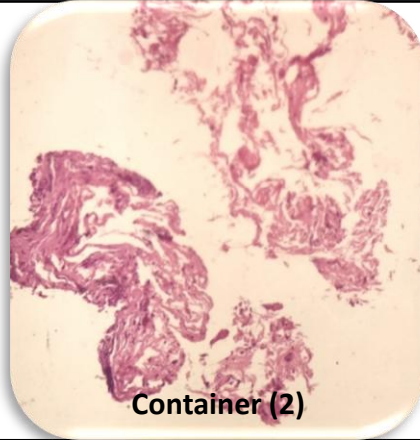

SPECIMEN

Container (1) EBLB Endobronchial biopsy.
Container (2) TBLB Transbronchial biopsy.

GROSSING

Received container labeled as (1) tiny tissue piece.
Received container labeled as (2) tiny tissue piece.

Microscopy

(1) Section examined shows lining epithelium (ciliated columnar) having round to oval nucleus. Deeper tissue shows fibrocollagenous, blood vessels, inflammatory cells, lymphocyte.

No malignant and no granuloma seen.

(2) Section examined shows fibrocollagenous tissue, blood vessels and inflammatory cells.

No granuloma and no malignant cells seen in sample received .

Note : All biopsy specimen will be stored for 15 (fifteen) days, block and slides for 5 (five) years only from the time of receipt at the laboratory. No request ,for any of the above ,will be entertained after the due date.

Reference

- i) Rosai and Ackerman's Surgical Pathology.
- ii) Modern Surgical Pathology

**Gulshan Yadav, MD
Consultant Pathologist**