

<b>Patient Name</b>	<b>Mrs. NARESH</b>	<b>Client Name</b>	Life Care Path Lab, Tauru	<b>Specimen Received</b>	23/11/2018
<b>Age/Sex</b>	37/F	<b>Client Code</b>	MolQ1518P	<b>Specimen Type</b>	Tissue
<b>Patient ID</b>	011811230191	<b>Ref. Doctor</b>		<b>Collection Date</b>	23/11/2018
<b>Specimen ID</b>	MOLQ/B-1278/18			<b>Report Date</b>	27/11/2018

## SURGICAL PATHOLOGY REPORT

### UTERUS

#### DIAGNOSIS

**LEIOMYOMA**

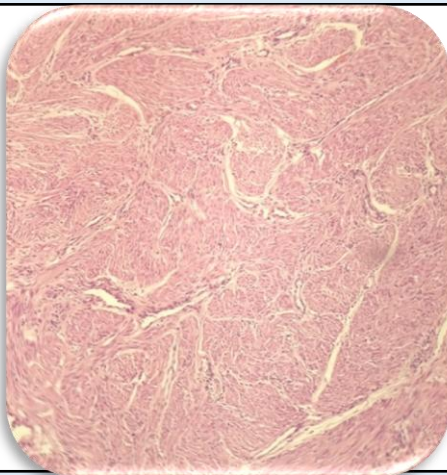

#### SPECIMEN

Uterus

#### GROSS

Received 10x8 cm uterus with cervix with bilateral adnexa. Ovary size 4x2 cms, 3x2 cms.

#### Microscopy

Section examined shows

1. Endometrium with proliferative phase
2. Myometrium with muscle bundles
3. Cervix with mononuclear inflammatory cells
4. Fibroid with interlacing muscle bundles
5. Ovary with simple cyst and tube unremarkable
6. Other ovary with hemorrhagic cyst and tube unremarkable

**Note :** All biopsy specimen will be stored for 15 (fifteen) days, block and slides for 5 (five) years only from the time of receipt at the laboratory. No request ,for any of the above ,will be entertained after the due date.

#### Reference

- i) Rosai and Ackerman's Surgical Pathology.
- ii) Modern Surgical Pathology.

**Gulshan Yadav, MD**  
Consultant Pathologist