

Patient Name	Mrs. HARENDRI DEVI	Client Name	Agarwal Pathology,	Specimen Received	23/11/2018
Age/Sex	56/F		Agra	Specimen Type	Tissue
Patient ID	011811230003	Client Code	MolQ1420CM	Collection Date	23/11/2018
Specimen ID	MOLQ/B-1274/18	Ref. Doctor	DR R.C AGRAWAL JI	Report Date	24/11/2018

SURGICAL PATHOLOGY REPORT

GALL BLADDER.

DIAGNOSIS

CHOLECYSTITIS AND CHOLELITHIASIS.

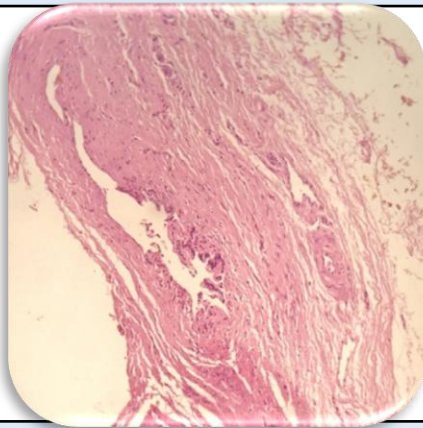

SPECIMEN

Gall Bladder.

GROSS

Received 6.2x3.8cm long gallbladder .

Microscopy

1. Section examined shows ulcerative mucosa and Rokitansky-Aschoff sinuses with fibrocollagenous tissue.

Note : All biopsy specimen will be stored for 15 (fifteen) days, block and slides for 5 (five) years only from the time of receipt at the laboratory. No request, for any of the above, will be entertained after the due date.

Reference

- i) Rosai and Ackerman's Surgical Pathology.
- ii) Modern Surgical Pathology.

**Gulshan Yadav, MD
Consultant Pathologist**