

Patient Name	Mr. TAYYAB	Client Name	Global Diagnostic Center,	Specimen Received	22/11/2018
Age/Sex	40 YRS/M		Tauru	Specimen Type	Tissue
Patient ID	011811220243	Client Code	MolQ1703P	Collection Date	22/11/2018
Specimen ID	MOLQ/B-1272/18	Ref. Doctor		Report Date	24/11/2018

SURGICAL PATHOLOGY REPORT

Foot swelling

DIAGNOSIS

HYPERKERATOSIS WITH GRANULATION TISSUE.

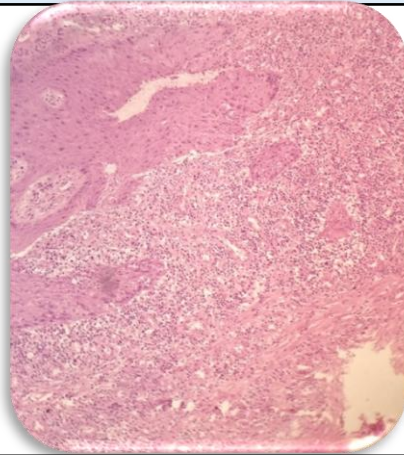

SPECIMEN

Foot swelling

GROSS

Received multiple greyish white tissue piece.

Microscopy

1. Section examined shows squamous lining epithelial having round nucleus with hyperkeratosis and parakeratosis.
2. Deeper tissue shows lymphocytes, polymorphs, blood vessel.
3. No malignant and no granuloma seen.

Note : All biopsy specimen will be stored for 15 (fifteen) days, block and slides for 5 (five) years only from the time of receipt at the laboratory. No request, for any of the above, will be entertained after the due date.

Reference

- i) Rosai and Ackerman's Surgical Pathology.
- ii) Modern Surgical Pathology.

A handwritten signature in black ink, appearing to read 'Gulshan'.

Gulshan Yadav, MD
Consultant Pathologist