

Patient Name	Mrs. GEETA DEVI	Client Name	Civil Hospital-P	Specimen Received	21/11/2018
Age/Sex	30/F			Specimen Type	Tissue
Patient ID	011811210196	Client Code	MolQ1681P	Collection Date	21/11/2018
Specimen ID	MOLQ/B-1267/18	Ref. Doc	DR SAURABH DESWAL	Report Date	23/11/2018

SURGICAL PATHOLOGY REPORT

GALL BLADDER.

DIAGNOSIS

CHOLECYSTITIS AND CHOLELITHIASIS.

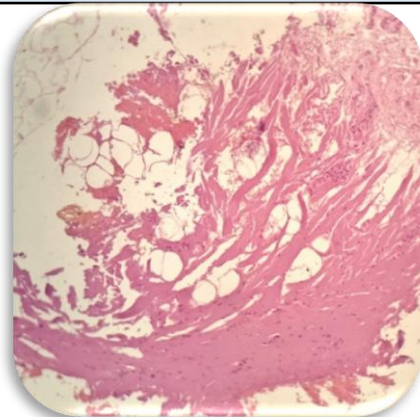

SPECIMEN

Gall Bladder.

GROSS

Received Autolyzed 6.2x3.2cm long gallbladder .

Microscopy

1. Section examined shows autolyzed lining epithelial and rokitansky aschoff sinus with fibrocollagenous tissue.

Note : All biopsy specimen will be stored for 15 (fifteen)days, block and slides for 5(five) years only from the time of receipt at the laboratory. No request ,for any of the above ,will be entertained after the due date.

Reference

- i) Rosai and Ackerman's Surgical Pathology.
- ii) Modern Surgical Pathology.

A handwritten signature in black ink, appearing to read 'Gulshan', written over a light blue rectangular background.

**Gulshan Yadav, MD
Consultant Pathologist**