

Patient Name	Mrs. SHARDA	Client Name	Yadav Lab-B	Specimen Received	18/11/2018
Age/Sex	48/F	Client Code	MOLQ1095CM	Specimen Type	Tissue
Patient ID	011811180191	Ref. Doctor	Dr. MANJU YADAV	Collection Date	18/11/2018
Specimen ID	MOLQ/B-1258/18			Report Date	20/11/2018

SURGICAL PATHOLOGY REPORT

UTERUS

DIAGNOSIS

LEIOMYOMA.

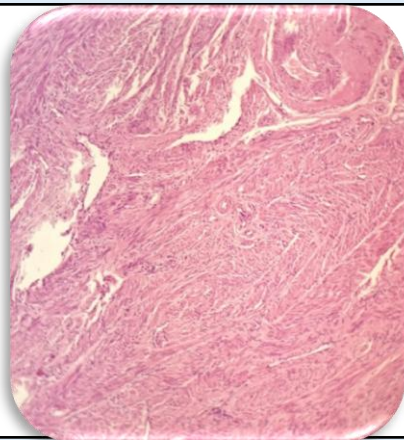

SPECIMEN

Uterus

GROSS

Received 7x4.3cm uterus with cervix with bilateral adnexa ovary size measuring 3x2 and 2x2.5 cm. Cut section shows 3x2cm fibroid.

Microscopy


Section examined shows

1. Endometrium with proliferative phase.
2. Myometrium with adenomyosis.
3. Cervix with mononuclear inflammatory cells.
4. Fibroid with interlacing muscle.
5. Ovary with haemorrhagic cyst and tube unremarkable.
6. Other ovary and tube unremarkable

Note : All biopsy specimen will be stored for 15 (fifteen) days, block and slides for 5 (five) years only from the time of receipt at the laboratory. No request, for any of the above, will be entertained after the due date.

Reference

- i) Rosai and Ackerman's Surgical Pathology.
- ii) Modern Surgical Pathology.


Gulshan Yadav, MD
Consultant Pathologist