

Patient Name	Mr. MANOJ 19550	Client Name	Pushpanjali Hospital	Specimen Received	15/11/2018
Age/Sex	43/m		(Rewari)	Specimen Type	Tissue
Patient ID	011811150211	Client Code	MolQ1789CM	Collection Date	15/11/2018
Specimen ID	MOLQ/B-1249/18	Ref. Doctor		Report Date	17/11/2018

SURGICAL PATHOLOGY REPORT

GALL BLADDER.

DIAGNOSIS

CHOLECYSTITIS AND CHOLELITHIASIS.

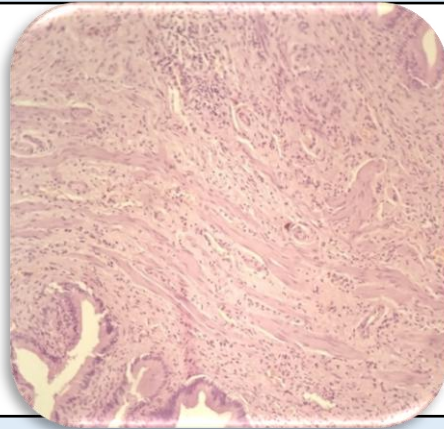

SPECIMEN

Gall Bladder.

GROSS

Received 4x2.8cm long gallbladder

Microscopy

1. Section examined shows ulcerative mucosa and rokitansky aschoff sinus with fibrocollagenous tissue and inflammatory cells.

Note : All biopsy specimen will be stored for 15 (fifteen)days, block and slides for 5(five) years only from the time of receipt at the laboratory. No request ,for any of the above ,will be entertained after the due date.

Reference

- i) Rosai and Ackerman's Surgical Pathology.
- ii) Modern Surgical Pathology.

A handwritten signature in black ink, appearing to read 'Gulshan', written over a light blue rectangular background.

**Gulshan Yadav, MD
Consultant Pathologist**